



Carotid Duplex Report

Patient Name: SAWYER, SUSAN
DOB: 23-Mar-55

Physician: RASTOGI
Exam Date: 3-Aug-23

Right	ICA	CCA
*PSV:	102	59
*EDV:	20	12
RICA STENOSIS:	< 20%	

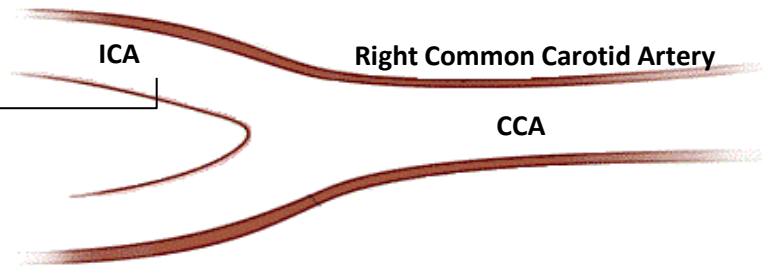

Left	ICA	CCA
*PSV:	44	69
*EDV:	14	14
LICA STENOSIS:	< 20%	

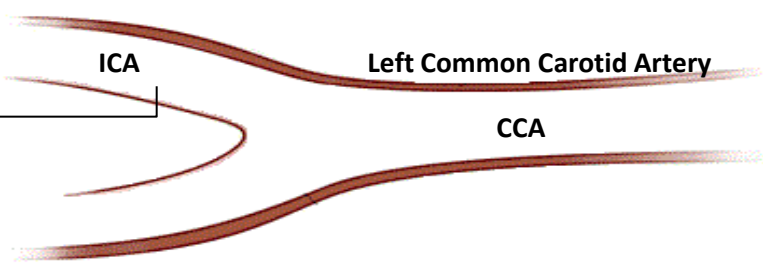

Left Vertebral Artery
Velocity: 36
Direction: Antegrade

Right Vertebral Artery
Velocity: 19
Direction: Antegrade

Vertebral Artery



COMMENT: Dynamic ultrasound scanning of the neck was performed with carotid duplex (Doppler & B-Mode ultrasound) arterial analysis including color flow and spectral analysis; Impression: Normal bilateral carotid duplex ultrasound exam.

Physicians Signature: _____



